



Your Logo Here

Structured
Ultrasound
Reporting

New York Doctor's Medical Center

56 Berent Ave. New York, NY 07002
Tel: 212-541-1900 Fax: 212-541-1199



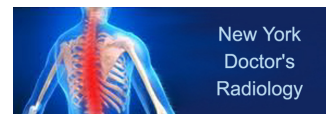

Your Logo Here

Abdominal

Signed Final 10/31/2012 12:44

Patient Info

ID #: 11223344 Name: Michael H Demopatient D.O.B.: 02/03/70 (42 yrs) Date: 10/31/2012 11:04

Performed By

Performed By: Mark Serle RDMS Referred By: James E Stark MD
Attending: Joseph Anderson, MD
Exam Location: Radiology Dept.

Service(s) Provided

Abdomen Complete
Retroperitoneal Complete

Indications

Pain RUQ
Vomiting

Technique/Scan Quality

Scan Quality: Satisfactory

Liver

Right Lobe Length: 10.0 cm
Echogenicity/Echotexture: Normal
Portal Veins: Normal Appearance Hepatic Veins: Normal Appearance

Gallbladder

Cholelithiasis: **Single, mobile stone** Focal Tenderness: **Murphy's sign present**
Wall Thickness: **Mild thickening measuring: 3mm**

Biliary Tract

Intrahepatic Ducts: No dilatation visualized
Extrahepatic Ducts: No dilatation visualized
Common Duct Size: 5.0 mm

Pancreas

Head: Within normal limits Body: Within normal limits
Tail: Within normal limits Uncinate Process: Poorly visualized
Duct: No abnormality visualized

Spleen

Size (cm) L: 12.0 AP: 3.0 TV: 7.0 Vol (ml): 131.9
Comment: No abnormality visualized.

Right Kidney

Size (cm) L: 11.1 AP: 5.0 TV: 5.0

Lesions

#	Date	Location	Description	L(cm)	AP(cm)	TV(cm)
1	10/31/12	Upper Pole	Cyst - simple	3.1	2.0	2.1
2	10/31/12	Upper Pole	Cyst - simple	3.0	2.1	2.0

Left Kidney

Size (cm)	L: 11.0	AP: 5.0	TV: 5.0		
Cortical Thickness:	Normal			Hydronephrosis:	None
Cortical Echogenicity:	Normal			Ureter:	Not visualized.

Aorta**Measurements (cm):**

Proximal	AP: 2.5	TV: 2.5
Mid	AP: 2.0	TV: 2.0
Distal	AP: 1.5	TV: 1.5

IVC

Normal in caliber, where visualized

Fluid Collections

No fluid collections

Impression

Abdominal ultrasound was performed today.
Normal appearing liver parenchyma, portal and hepatic veins.
Cholelithiasis with a single mobile stone. Gallbladder wall measures 3 mm. Positive Murphy's sign noted.
CBD measures 5.0 mm. No intrahepatic or extrahepatic ductal dilatation.
The pancreatic head, body and tail appear normal. Normal appearing spleen.
There is a right upper pole renal cyst noted.
Normal appearing aorta and inferior vena cava with no enlarged lymph nodes seen. No fluid collections noted.
Please correlate with clinical findings.

Thank you for sharing in the care of Michael H Demopatient with us. Please do not hesitate to contact us if you have any questions or concerns.



Joseph Anderson, MD

Electronically Signed Final Report 10/31/2012 12:44